



2025

KARNATAKA RADIOLOGY EDUCATION PROGRAM

Apollo Hospitals, Bengaluru
Contributor of the Series

Case 6



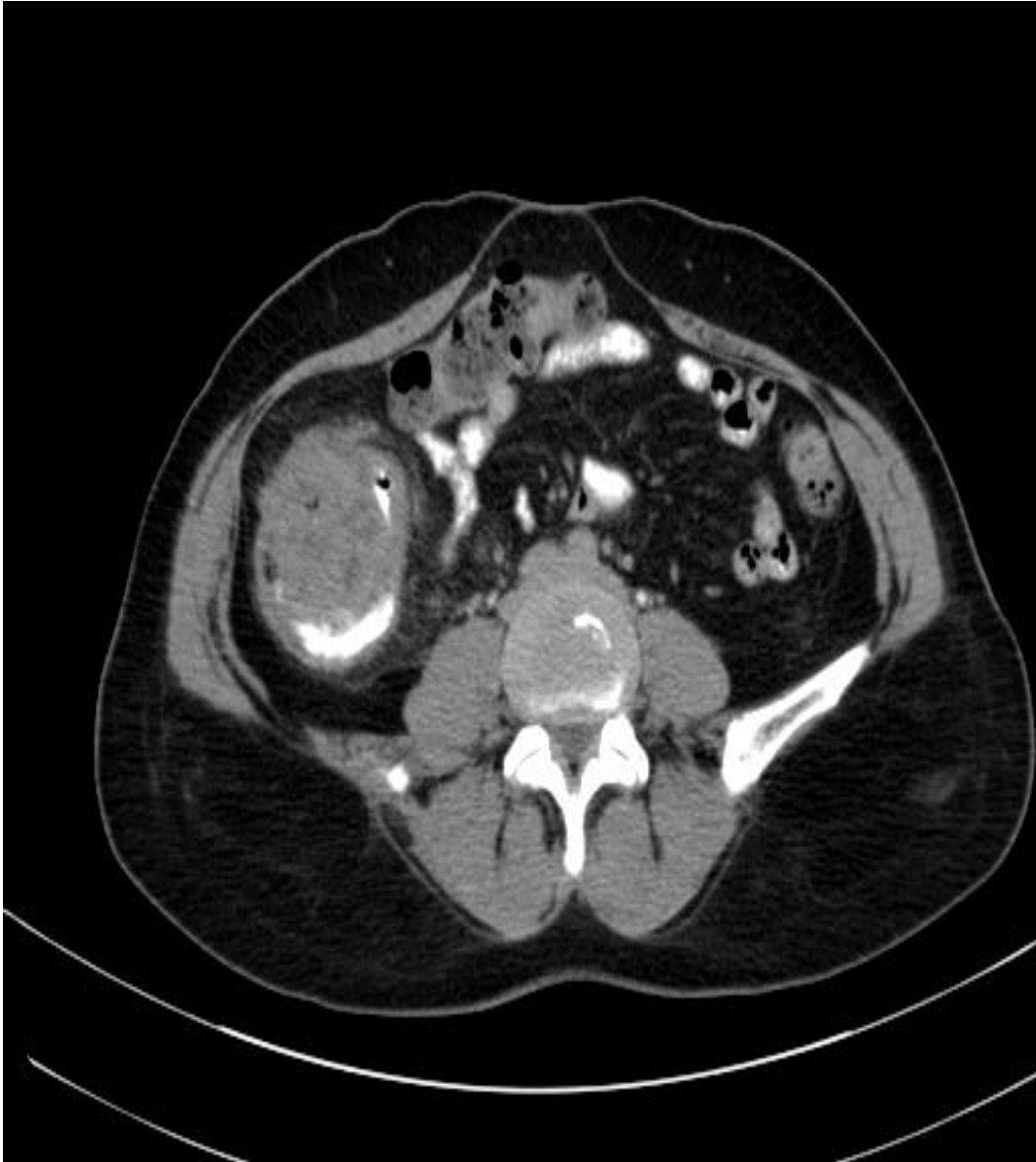

Representative image on CECT of another patient with ascending colon mass – more commonly a large polypoidal mass; on the contrary, the left colonic masses are generally concentric / hemicircumferential, causing typical apple core deformity